

Alterations in Catecholamine Neurons of the Locus Coeruleus in Senile Dementia of the Alzheimer Type and in Parkinson's Disease With and Without Dementia and Depression

V. CHAN-PALAY AND E. ASAN

The Neurology Clinic, University Hospital, CH-8091 Zurich, Switzerland

ABSTRACT

The present study provides qualitative and quantitative investigations of the norepinephrine (NE) neurons in the locus coeruleus (LC) in two neurodegenerative disorders, the senile dementia of the Alzheimer type (SDAT) and Parkinson's disease (PD). The group of PD subjects was subdivided into cases without dementia (P-D), cases with dementia, L-dopa responsive (P+D), and cases with fulminant dementia whose motor disorder symptoms were L-dopa nonresponsive (P+D/L-dopa non-responsive). NE neurons were demonstrated by immunocytochemistry against tyrosine hydroxylase (TH). Quantitations of neuronal parameters and cell numbers and three-dimensional reconstructions of the LC were carried out with a computer-assisted system.

In SDAT cases, the rostrocaudal LC length (13 ± 2.2 mm) is shorter than in controls (14.9 ± 1.4 mm). The four basic LC neuron classes found in the normal human brain (large multipolar, large "bipolar," small multipolar, and small "bipolar" neurons; Chan-Palay and Asan: *J. Comp. Neurol.* this issue) are recognizable, but many cell somata are swollen and misshapen with fore-shortened, thick, and less branched dendrites. LC neuron numbers are reduced (between -3.5% and -87.5%). Neuron loss is greatest in the rostral part, less in the middle, and least in the caudal part.

In PD cases, the rostrocaudal length (12.4 ± 1.5 mm) is shorter than in SDAT and controls. The neuronal morphology is more severely altered than in SDAT. The basic neuron classes are hardly distinguishable. Most cell bodies are swollen; they frequently contain Lewy bodies; and the dendrites are short and thin with absent or reduced arborizations. Neuron numbers are more reduced than in SDAT (between -26.4% and -94.4%). Alterations are as severe caudally as rostrally in P-D, and P+D/L-dopa nonresponsive cases. P+D cases are more severely affected rostrally. The presence of depression in SDAT and Parkinson's patients is accompanied by the greatest loss of LC neurons. On the basis of morphological alterations of the TH-immunoreactive neurons, and the degree and topographical distribution of neuron loss, a differentiation is possible between the LC in normal brain and that in SDAT and PD for diagnostic purposes.

Key words: tyrosine hydroxylase, immunocytochemistry, diagnosis

The locus coeruleus (LC), the most important source of norepinephrine (NE) input to almost every region of the brain (Foote et al., '83), has been shown to be affected in several neurologic and psychiatric disorders—namely, idiopathic and postencephalitic Parkinson's disease, Haller's disease, ataxia disease, Alzheimer's disease, paranoid schizophrenia, and a special form of endogenous depression (Van Dongen, '81). On the basis of results from animal experiments the LC has been postulated to influence sleep-wake cycles, the level of vigilance, and emotion (Chan-Palay and Asan, '89). Van Dongen ('81) has suggested that dysfunction

of the nucleus and the central NE system may cause some of the mental impairment in the neurodegenerative diseases mentioned above.

Senile dementia of the Alzheimer type (SDAT) and Parkinson's disease (PD) are progressively disabling diseases, and their high incidence and prevalence rates in the aging society are of great significance. The outstanding feature of SDAT is a progressive dementia, which from certain clinical

Accepted April 19, 1989.

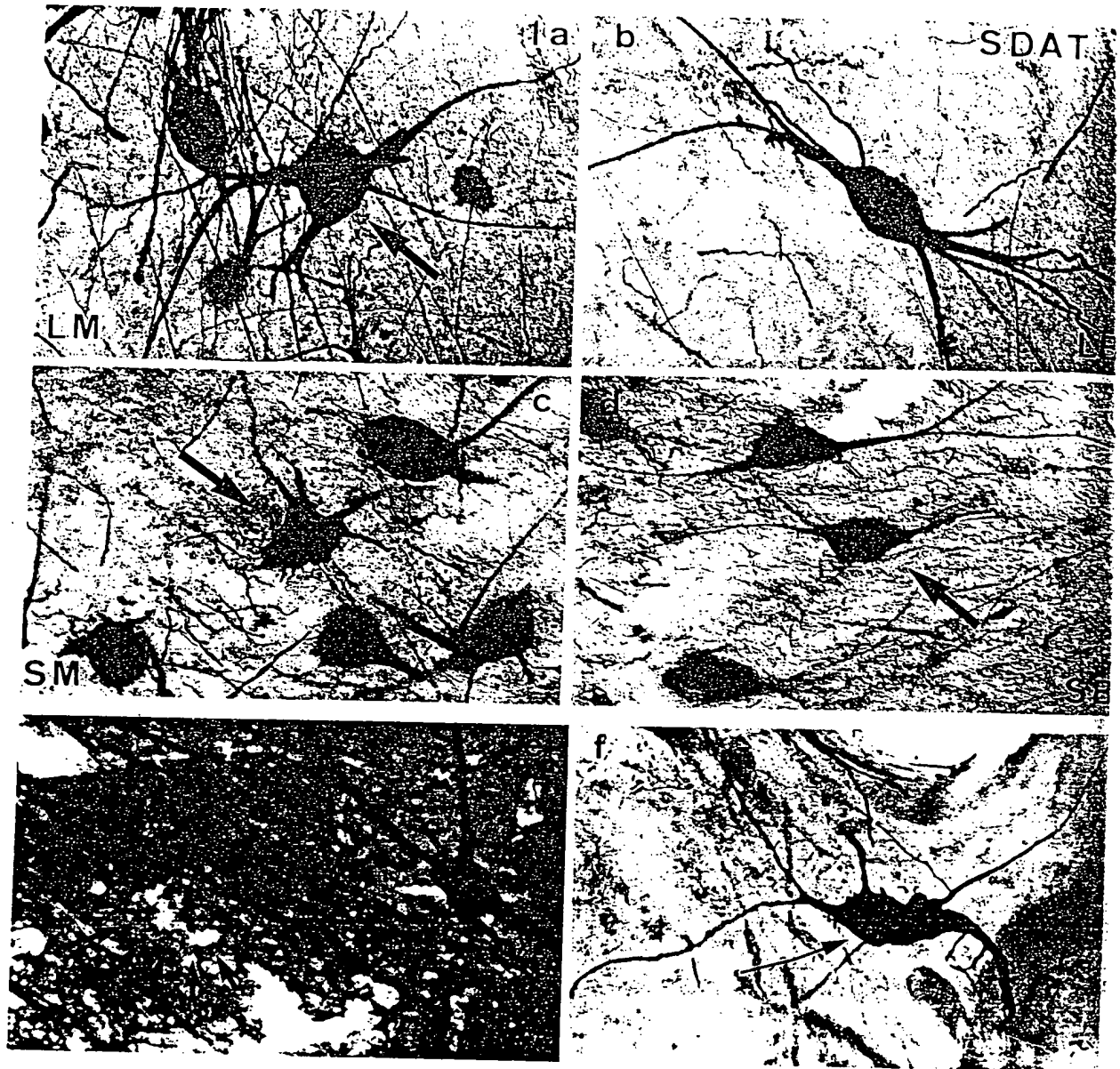

Fig. 1. Individual TH-immunoreactive neurons of the LC in SDAT. The four morphological classes typical for normal human LC (see Chan-Palay and Asan, '89, Figs. 1-3) are basically recognizable. The cell bodies of all neurons appear swollen, their outlines blurred. Dendrites are thick and occasionally foreshortened (a and b) and have few branches (c and d). a: Large multipolar (LM; arrow). b: Large "bipolar" (LB). c: Small

multipolar (SM; arrow). d: Small "bipolar" (SB; arrow) neuron. e: Fluorescence microscopic picture of the LC in SDAT (thioflavin/TH immunocytochemistry double stain). Neuritic plaques (arrows) are seen among the dark TH-immunoreactive neurons and processes. f: Typical misshapen large cell of the "bipolar" type. The nucleus is bulging into the somatic outline (arrow). PAP method. $\times 450$.

symptoms of amnesia, aphasia, and visuospatial disorder progresses to total disorientation, lack of motor coordination, incontinence, and aphasia. The main symptomatic features are generally attributed to a failure of function of certain cortical areas—mainly, the temporal and frontal lobes (Mann and Yates, '86). Neuropathologically, SDAT is characterized by severe cortical atrophy and cell loss as well as a high number of neurofibrillary tangles and neuritic plaques

in the neocortex and hippocampus (Van Dongen, '81). In addition, several subcortical afferent projection systems are disturbed in the disease—namely, those based on acetylcholine, NE, and serotonin (Mann and Yates, '86, for review; Jellinger, '87; Chan-Palay, '88). The occurrence of extrapyramidal signs in SDAT (Mölsä et al., '84) suggests involvement of dopaminergic pathways in some cases (Jellinger, '87).

TABLE 1. Vital Data of Three Representative Age-Matched Control Cases, of Cases of Senile Dementia of the Alzheimer Type (SDAT), and of Cases of M. Parkinson Without (P-D) and With Dementia (P+D), of Cases of M. Parkinson Nonresponsive to L-Dopa Treatment (P+D/Dopa-), Including Counts of Neuritic Plaques (*) and Neurofibrillary Tangles (+) in Hippocampus CA1 and in Temporal and Parietal Cortex¹

	Age	Sex	Postmort. delay	Clinical diagnosis	Cause of death	Cal hippoc.	Temp. cortex	Pariet. cortex	Sub. nigra
1	78	f	1.5	Control	Septic shock	0/0	0/0	0/0	—
2	79	m	6	Control	Pneumonia	0/0	0/0	0/0	—
3	83	f	10	Control	Myoc. infarct	0/+	0/0	0/0	—
4	71	f	3	SDAT	Pneumonia	***/+ + +	***/+ + +	**/+ +	—
5	72	m	5	SDAT	Broncho-pneumonia	***/+ +	**/+ +	*/+	—
6	74	f	9.5	SDAT	Pulmon. embolism	*/+ + +	*/+ +	0/+	—
7	77	f	4	SDAT	Pneumonia	***/+ + +	***/+ + +	**/+ +	—
8	78	m	16	SDAT	Pulmon. embolism	**/+ + +	**/+ +	*/+	—
9	78	f	5	SDAT	Broncho-pneumonia/depr. ²	*/+ + +	**/+ +	0/+	—
10	84	f	14	SDAT	Pneumonia	**/+ + +	**/+ +	**/+ +	—
11	85	f	5	SDAT	Broncho-pneumonia	*/+ + +	**/+ +	*/+	—
12	76	f	7	(P-D)	Pulm. embolism	0/0	0/0	0/0	++
13	85	f	10.5	(P-D)	Pneumonia	0/0	0/0	0/0	++
14	83	f	14	(P-D)	Pulmon. embolism	0/0	0/0	0/0	++
15	85	m	21	(P+D)	Broncho-pneumonia	0/+	0/0	0/0	++
16	90	m	6	(p+D)	Cardiac insuff.	*0	0/0	0/0	++
17	79	m	5.5	(P+D/dopa-)	Broncho-Pneumonia/depr. ²	0/+	0/0	0/0	++
18	82	m	3.5	(P+D/dopa-)	Pneumonia/depr. ²	*0	0/0	0/0	++

¹Counts made at 250x magnification in a total of 20 visual fields, expressed in number per sq. mm. 0 = minimum plaques or tangles (0-1); *, + = few plaques or tangles (2-10); **, + + = moderate plaques or tangles (10-20); ***, + + + = numerous plaques or tangles (>20). Substantia nigra shows gliosis, cell loss, neuron pigmentation and Lewy bodies: + +; or no changes: —.

²Depression.

Investigations of the functional role of the LC-NE system in SDAT have previously focused on the study of LC cellular neuropathology and measurements of NE content in the various cortical projection areas of the LC. Quantitative investigations using the neuromelanin pigment as a marker for NE neurons have demonstrated a reduction of neuron numbers in the LC in most cases of SDAT (Tomlinson et al., '81; Mann et al., '82, '83, '84; Bondareff et al., '82) with a high incidence of neuropathologic markers such as neurofibrillary tangles and neuritic plaques and, occasionally, Lewy bodies in the remaining neurons. Recent studies using catecholamine biosynthetic enzymes have also demonstrated a loss of LC-NE neurons in SDAT (Iversen et al., '83; Ingram et al., '87a,b), though with differing total neuron numbers in control and SDAT cases (approx. 9,500 and 4,100 neurons for controls and SDAT cases respectively in Iversen et al., '83 and 27,600 and 7,700 in Ingram et al., '87a). This cell loss from the LC was reported to be topographically distributed (Lockhart et al., '84; Marcyniuk et al., '86; Ingram et al., '87a,b). NE level, dopamine- β -hydroxylase (DBH) activity, and the levels of several other NE markers have been shown to be decreased in LC projection areas both in antemortem biopsies (Palmer et al., '87) and in postmortem brain tissue (Mann et al., '82; Iversen et al., '83; Arai et al., '84; Lockhart et al., '84), indicating a deficiency of the NE transmission in SDAT. Correlation between cortical plaque formation (Marcyniuk et al., '86), cortical NE levels (Lockhart et al., '84), and LC neuron loss in the anterior and central regions of the LC known to project to these areas in animals (Mason and Fibiger, '79; Loughlin et al., '82) have been reported. Also, the severity of cortical plaque incidence has been correlated with the degree of reduction of LC neuron number (Tomlinson et al., '81). Though suggested by this author, no direct correlation between the severity of dementia and the extent of LC damage has been demonstrated. One recent study, however, has shown a positive correlation of the occurrence of depression in SDAT with the decrease in LC neuron number (Ross et al., '87).

Lesions of brainstem nuclei including the LC with neuropathologic changes such as Lewy bodies and neurofibrillary tangles in PD have been described many years ago (Greenfield and Bosanquet, '53), and the Parkinsonian state and lesions similar to those found in the disease are caused by the administration of the neurotoxin 1-methyl-4-phenyl-

1,2,3,6-tetrahydropyridine in the macaque monkey (Mitchell et al., '85). Even though PD is principally a disorder of locomotion, it is now generally accepted that in a number of patients progressive mental impairment occurs in the course of the disease. Some authors have reported dementia in more than 50% of cases of PD (Hakim and Mathieson, '79; Wettstein et al., '86). According to the responsiveness to L-dopa treatment, Lieberman et al. ('79) have postulated that two separate disorders can be distinguished in PD: an exclusively motor disorder occurring in a younger population with a longer and more benign course and a better response to L-dopa; and another, a motor followed by a cognitive disorder occurring in an older population with a more fulminant course and a poorer response to L-dopa. There exists a controversy over the distinction of "cortical" dementia found in SDAT and "subcortical" dementia present in PD patients. Several authors have claimed that in neuropsychological tests the dementia of SDAT, characterized mainly by aphasia, amnesia, agnosia, and apraxia, can be distinguished from that found in PD patients, in whom the dementia is characterized by slowness of mental processing, forgetfulness, impaired cognition, apathy, and depression (Cummings and Benson, '84; Huber and Paulson, '85; Huber et al., '86), while others have found no psychopathological difference between demented PD and SDAT patients (Mayeux et al., '83; Wettstein et al., '86). Whitehouse ('86), reviewing clinical, neuropathological, and neurochemical studies, finds little support for classifying dementias into "cortical" and "subcortical" types. Some investigators have suggested that the dementia in PD displays a pattern of impairment typical for a lesion of the frontal lobe (Caltagirone et al., '85), and a laterality of the disease has been suggested on the basis of the finding that patients with greater disease involvement on the left side of the body showed greater neuropsychological impairment than those more affected on the right side (Direnfeld et al., '84).

The question of whether the incidence of cortical plaques and tangles is correlated to the severity of dementia in PD is still also somewhat controversial. Early reports have shown a more frequent occurrence of neuritic plaques and neurofibrillary tangles in demented PD patients than in nondemented (Boller et al., '80; Boller, '85), thus suggesting coincidental SDAT in these patients. Other authors could not demonstrate a positive correlation between neurofibrillary

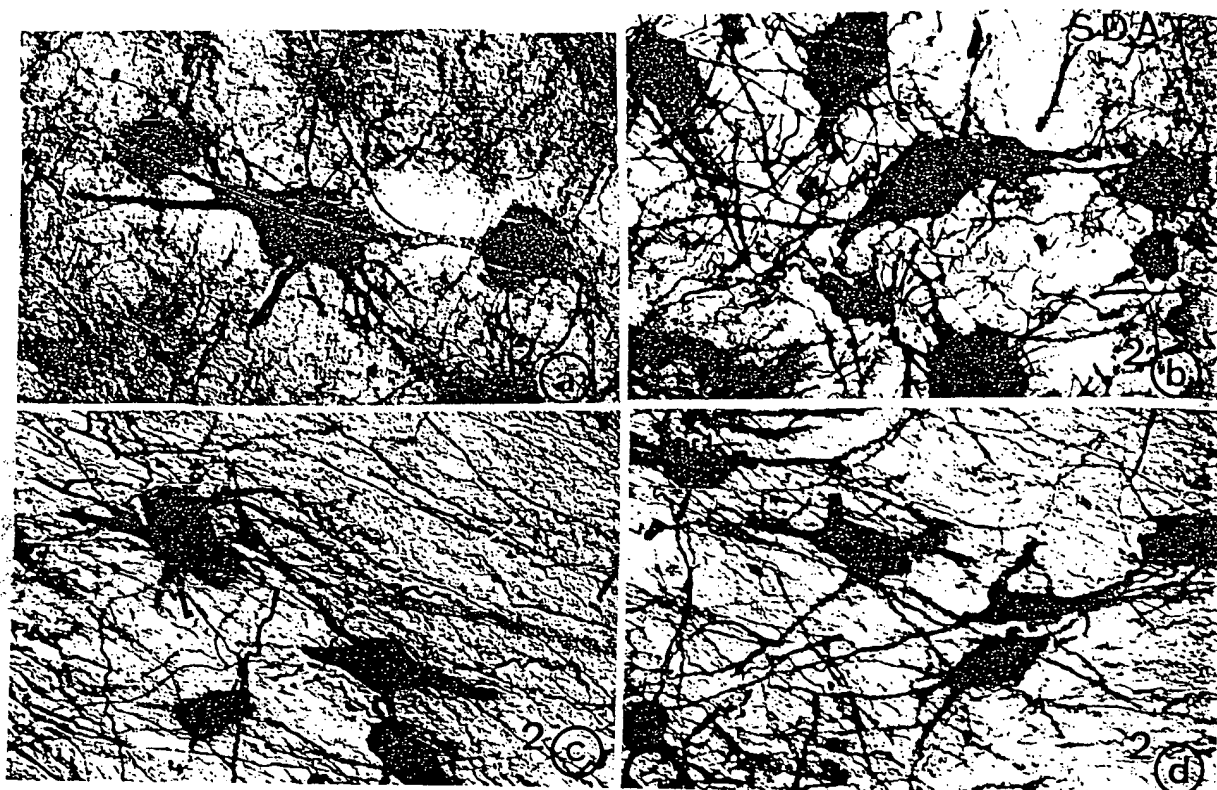

Fig. 2. Groups of TH-immunoreactive neurons in the LC in SDAT. Typical misshapen cell bodies of large (a and b) and small cells (c and d) with thick and short dendrites. PAP method. $\times 450$.

tangle and neuritic plaque formation and dementia but reported a severe cell loss in the LC more frequently in demented PD patients than in those without symptoms of dementia (Mann and Yates, '83; Gaspar and Gray, '84). A correlation between the coeruleocortical NE system and dementia has also been suggested on the basis of modifications in the number of adrenergic receptors in demented PD patients (Cash et al., '84).

In view of the findings concerning the LC in SDAT and PD briefly reviewed above, it is desirable to have a more precise knowledge of the LC alterations on a cellular, quantitative, and qualitative basis, employing chemically specific methods. Our goal in the present study is to investigate in detail the morphological alterations of chemically identified NE-synthesizing LC neurons and the nucleus as a whole in patients suffering from SDAT and in demented and nondemented patients with PD by using computer-assisted morphological quantitations and analyses and to compare these results with the normal morphology of the nucleus and the LC in a depressed patient (Chan-Palay and Asan, '89). We hope to provide clear information from postmortem studies of the NE neurotransmitter system in these dementing disorders as a step towards a systematic understanding of the transmitter deficiencies in these diseases. We expect also to provide the means for a differentiation between these various dementias based upon differences in the changes wrought in the locus coeruleus NE system.

MATERIALS AND METHODS

The Zürich study on dementia is an interdisciplinary program to follow longitudinally a group of demented patients and their age-matched nondemented cohorts permanently residing in the chronic care hospitals for the elderly. The patients are selected on the basis of their clinical symptomatology and neurological findings, regardless of exact age and sex. However, the majority of our cases are between the ages of 70 and 100 and the proportion of females is higher than males, reflecting the general demographic trends in society at large. The cases are placed in the following categories: 1) senile dementia of the Alzheimer type (SDAT); 2) Parkinson's disease (L-dopa responsive) without dementia (P-D); 3) Parkinson's disease (L-dopa responsive) with dementia (P+D); 4) Parkinson's disease or a Parkinsonism (L-dopa nonresponsive) with dementia (P+D/L-dopa nonresponsive); 5) age-matched controls; 6) young controls (ages 40-60). The patients are clinically followed for the total period of hospitalization (from 1½-5 years) to exitus. In this period a psychometric test battery consisting of lateralization index, activities of daily living, socialization scale, minimal (Zürich variant) status, Hamilton depression scale, involuntary movements and extrapyramidal movements scale, and memory tests are administered every 6 months in addition to complete neurological examinations. After exitus, all cases go to autopsy and a special transport

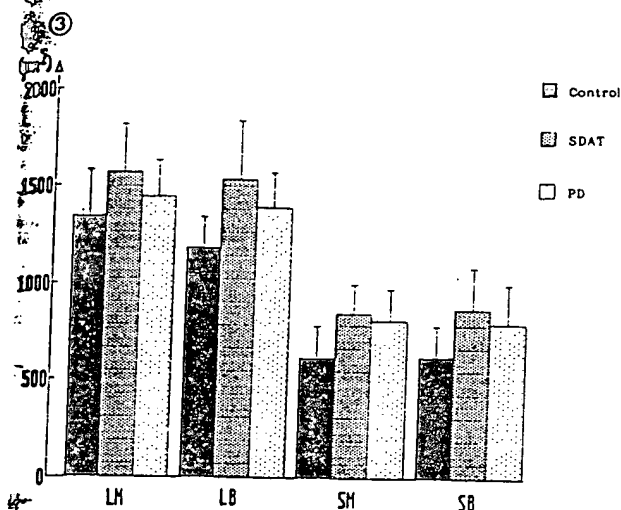

Fig. 3. Mean somatic areas ($n > 10$) and standard deviations of TH-immunoreactive LC neurons of different morphological classes (LM: large multipolar; LB: large "bipolar"; SM: small multipolar; SB: small "bipolar" neurons) of a paradigm age-matched control case (#3), an SDAT case (#7), and a PD case (#18).

stem is arranged in order to attain a shorter postmortem delay before autopsy. Cases with exitus over the weekends or holidays are dropped from the study at this stage.

In the present study normal controls included the brains of 12 patients, four male and eight female, ranging in age from 43 to 89 years, with no clinical history of neurological or psychiatric disease as confirmed by postmortem gross and microscopic neuropathological examination. Vital data and selection criteria for all control cases were described in detail in the previous paper (Chan-Palay and Asan, '89). The brains assembled in three paradigm control cases (Table 1) in the age group of the patients in the Alzheimer and Parkinson groups served as control values for quantitative analysis. Appropriate levels of normal cognitive function in the controls were shown by results of between 22 and 26 from a possible 30 points in the last available minimal status test. One case, #18, had an 18 year history of chronic depression without dementia, and a minimal status of 26.5 and 29 in multiple tests over 2 years (Chan-Palay and Asan, '89).

In the group of senile dementia of the Alzheimer type (SDAT), the brains of eight patients that had been clinically diagnosed were studied, two male and six female subjects in ages ranging from 71 to 85 years. Cases of dementia due to other neurological disorders, such as ischemia, multiple infarcts, Pick's disease, etc., were excluded. Postmortem delays ranged from 3 to 16 hours, with postmortem delays of 5 hours and less in five of the cases (Table 1). Counts of neurofibrillary tangles and neurofibrillary plaques were made on Bodily-silver-stained preparations at $\times 250$ magnification in a total of 20 separate visual fields in the hippocampus CA1, the temporal and parietal cortices. Mean values were calculated for these fields and expressed in number per square millimeter of tissue examined for each separate brain region. For all cases in this group, the counts yielded moderate to high indices of neurofibrillary plaques and tangles in the examined areas, which is indicative of SDAT (Table 1). The grossly impaired mental function in these patients was indicated by a score of 0 to 5 points in the last available

TABLE 2. Mean Somatic Areas ($n > 10$) and Standard Deviations of TH-Immunoreactive LC Neurons of Different Morphological Classes of a Paradigm Control Case (#3), an SDAT Case (#7), and a PD Case (#18)

Case (no.)	Age	Sex	Mean somatic area (μm^2) ¹			
			LM	LB	SM	SB
Control (3)	83	f	1,340 \pm 233	1,177 \pm 155	614 \pm 164	622 \pm 155
SDAT (7)	77	f	1,563 \pm 242	1,527 \pm 296	843 \pm 147	865 \pm 212
PD (18)	82	m	1,435 \pm 183	1,383 \pm 177	803 \pm 167	795 \pm 197

¹LM: large multipolar; LB: large "bipolar"; SM: small multipolar; SB: small "bipolar" neurons.

TABLE 3. Quantitative Data for Morphology of Individual Cells of Different Classes for an Age-Matched Control (Cont), a Case of SDAT, and a Case of Parkinson's Disease With Dementia (P+D), and the % Change

Cell ¹	Diagnosis (case no.)	Age	Sex	Soma area (μm^2)	% change from control	Total arbor length (μm)	% change from control
LM	Cont (3)	83	f	1,233	—	1,919	—
	SDAT (9)	78	f	1,691	+37	481	-75
	P+D (14)	83	f	1,214	-1.5	352	-82
LB	Cont (3)	83	f	1,345	—	2,177	—
	SDAT (9)	78	f	2,158	+60	808	-63
	P+D (14)	83	f	1,454	+8	531	-76
SM	Cont (3)	83	f	558	—	710	—
	SDAT (9)	78	f	891	+60	237	-67
	P+D (14)	83	f	635	+14	218	-69
SB	Cont (3)	83	f	516	—	1,034	—
	SDAT (9)	78	f	711	+38	316	-69
	P+D (14)	83	f	740	+43	292	-72

¹LM: large multipolar; LB: large "bipolar"; SM: small multipolar; SB, small "bipolar" cells.

minimal status tests. SDAT case #9 had a concurrent depression.

In the study of cases with Parkinson's disease seven diagnosed patients were included, ranging in age from 76 to 90 years, three male and four female cases. Clinically, two of the patients had PD responsive to L-dopa treatment without symptoms of dementia; five patients had histories of rapidly progressive dementia, with onset 2-3 years before death. Of these five demented patients, three were responsive to treatment with L-dopa; two were atypically depressed and their Parkinsonian symptoms did not respond to L-dopa treatment. The postmortem delays ranged from 3.5 to 21 hours and were less than 7 hours in four of the cases (Table 1). The clinical diagnosis of Parkinson's disease was confirmed at autopsy by both gross and microscopic neuropathological examination. The substantia nigra showed considerable cell loss, loss of pigmentation, numerous Lewy bodies, and gliosis pathognomic of Parkinson's disease in every case. Counts of neurofibrillary tangles and neuritic plaques were performed as described for the SDAT cases and yielded indices slightly higher for the demented Parkinson's patients than in the age-matched control and nondemented Parkinson's cases (Table 1). The last available minimal status test scores were 22-26 for the nondemented Parkinson's disease group and 11-17 for the demented patients.

Fixation and immunocytochemistry

The protocols used for fixation of the studied brainstems and immunocytochemistry were described in detail in the preceding paper (Chan-Palay and Asan, '89). Briefly, at autopsy the brains were perfused with 4% paraformaldehyde.

STRENGTH OF THE CONNECTION

(4)

LM

LB

SM

SB

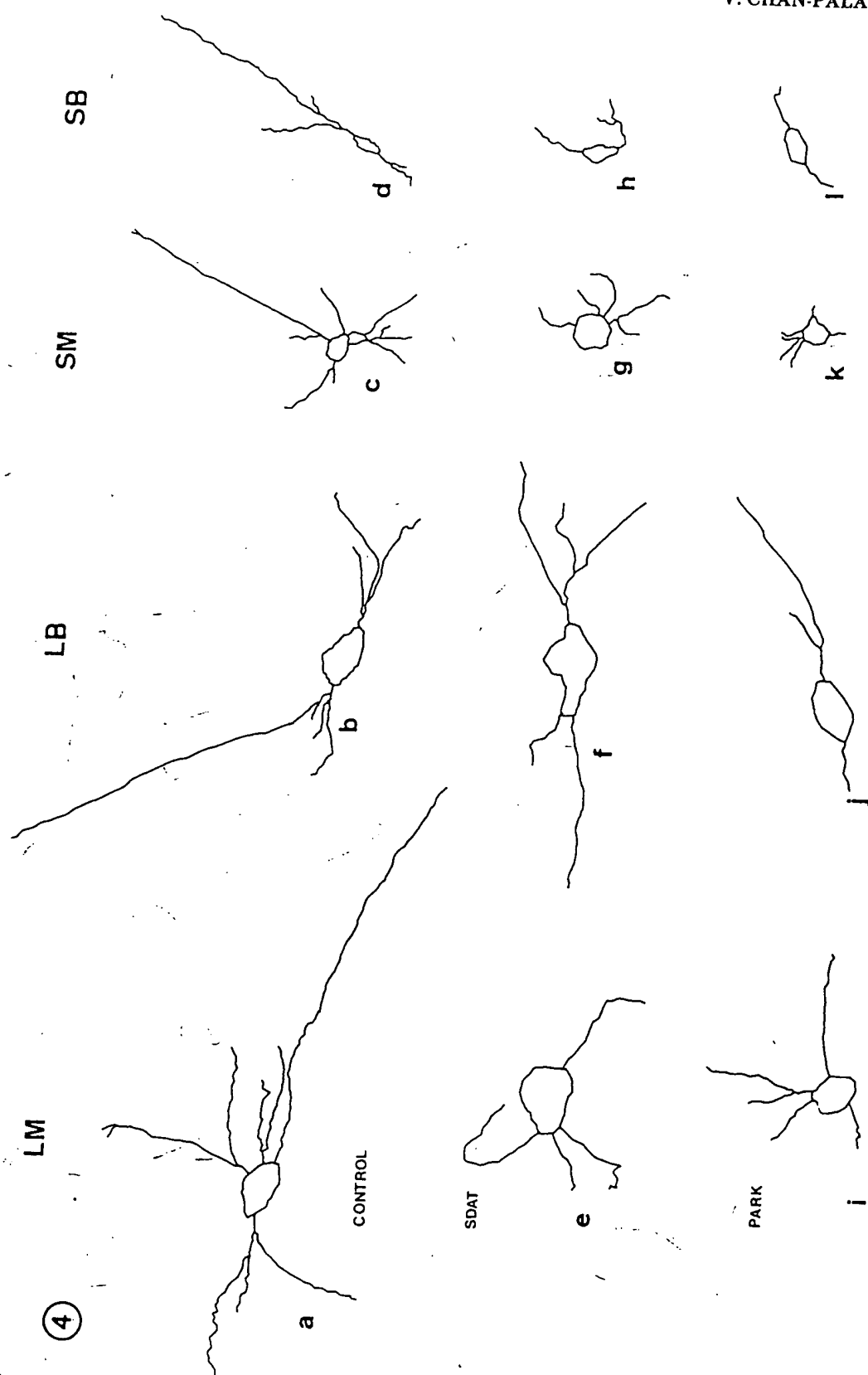

Figure 4

side (PFA); the brainstems were dissected and postfixed in PFA and Bouin's fixative. From the part of the brainstem containing the LC 70 μ m-thick serial vibratome sections were cut in the coronal plane and collected in series of every fifth section. One series was Nissl stained to confirm details of nuclear boundaries and serve as morphological reference, and immunocytochemical demonstration of tyrosine hydroxylase (TH) was performed on the other series. In the majority of cases, two adjacent series of sections were incubated with antiserum against TH (Eugene Tech, NJ) at a dilution of 1:1,200 and the reaction product in one series was visualized with the peroxidase-antiperoxidase (PAP) method with 3,3'-diaminobenzidine (DAB; Sigma Chemical Co.) as the chromogen. In the second series it was visualized with the immunogold-silver-staining (IGSS) method. Antibody specifications and technical details for reactions and controls have been described (Chan-Palay and Asan, '89). After comparison of the two visualization methods had showed that the results were equivalent, in the remainder of cases only one series of sections was incubated with antibodies against TH and visualized with the PAP method. Those coronal somata and processes in the LC that showed a specific reaction with antibodies against TH are referred to as TH immunoreactive in this paper and are presumed to be catecholaminergic and the terms are used interchangeably. Though the antiserum used in this study is of proven specificity, we are aware of the possibility that the antibody may recognize or provide positive reactions with similar or related molecules or as yet unknown molecules.

Double label with thioflavin for neuritic plaques

Every fifth section of the TH series of brainstem sections from the cases of SDAT was counterstained with 1% thioflavin (Sigma) for 30 minutes, differentiated in 70% alcohol, and dehydrated in an ascending alcohol series prior to coverslipping with Eukitt (Bern, Switzerland). These preparations were examined with fluorescence in addition to transmitted light microscopy to determine coexistence of TH-immunoreactive elements in neuritic plaques identified by the amyloid stain with thioflavin (Chan-Palay et al., '85, 6).

Computer-assisted quantitative morphological analyses

The computer system and the recording procedures used have been described in detail in the preceding paper (Chan-Palay and Asan, '89). Briefly, the immunocytochemically stained serial brainstem sections were reassembled in the correct anatomical order; the LC was outlined in the coronal plane (Olszewski and Baxter, '54), its rostral and caudal borders were determined, and its rostrocaudal length on both

sides of the brainstem was calculated. For the computer-assisted measurements of morphological parameters of TH-immunoreactive LC neurons and for the mapping and counting of neurons and the three-dimensional reconstruction procedure for the analysis of neuron distribution in the LC an IBM-AT-mouse-based user-interactive image analysis system with the Cellmate program (Bioquant, TN) was used. Outlines of individual cell somata and dendritic arbors were recorded for calculations of somatic areas and dendritic arbor length. Plots of these recordings served to illustrate alterations in individual neuron morphology. To ensure comparability all quantitative measurements of neuronal parameters were carried out on immunoreactive neurons stained with the PAP method. Cell counts were performed on all reassembled sections by cursor-marking the location of whole cell bodies with different symbols signifying different morphological classes of cells in all focal planes throughout the entire extent of the LCs of both sides of the brainstem. Neuron numbers on partially damaged sections were approximated either from the numbers counted on immediately adjacent TH-immunoreacted sections or from those counted in the contralateral LC of the same section and the ipsilateral LCs of the preceding and following sections of the same series. Total neuron numbers were calculated by the computer for the entire LCs and, by their differing recording symbols, differentiated according to the four neuron classes: Large multipolar (LM), large "bipolar" (LB), small multipolar (SM), and small "bipolar" (SB) neurons. The recordings of the reassembled sections were then aligned to match as closely as possible the situation in the intact brains, and an image of the three-dimensional distribution of the neurons was created by the computer. To facilitate comparison of three-dimensional distributions of neurons in the LC in brains of normal adults and of the neurologically diseased, the four LC-typical neuron classes were assigned different colours, and colour photographs of these reconstructions were made. Additionally, for the three-dimensional reconstruction of the solid shapes of the LCs and the fourth ventricle the perimeters of the catecholamine cell groups of the LCs on both sides of the brainstem were drawn on all aligned sections. Polygons were calculated from the outlined perimeters and an image of the structures in which they appeared as smoothly shaped solid bodies was created, thus facilitating the detection of differences in length and shape of the loci of both sides and of possible laterality. Black-and-white photomicrographs were made with a Zeiss photomicroscope fitted with Nomarski optics. Colour photographs of reconstructions were made directly from the monitor.

RESULTS

The morphological features found in the normal age-matched human LC described previously (Chan-Palay and Asan, '89) will be used as a basis for discussing disease-related alterations. The classification of TH-immunoreactive LC neurons into the four groups, large multipolar (LM), large "bipolar" (LB), small multipolar (SM), and small "bipolar" (SB), defined in the normal LC, was used for typifying the LC neurons in SDAT and Parkinson's disease. However, in the SDAT and Parkinson cases, alterations in neuron morphology and size made the basic features often difficult to recognize. The presence of neuritic plaques, torpedo formation, and Lewy bodies complicated the process of

Fig. 4. Plots from the computer recordings for quantitative morphological analysis of individual neurons of the four typical LC-NE neurons control (a-d), SDAT (e-h), and PD (i-l) brains by means of the Cellmate program. The first column of neurons consists of the large multipolar (LM) class cells; the second column of the large "bipolar" (LB) class cells; in the third column the small multipolar (SM) class cells; in the fourth column the small "bipolar" (SB) class cells are shown. Characteristic changes observed in the diseases are easily seen. Missed cell bodies and short dendrites with few branches in SDAT, small cell bodies and even shorter dendrites with fewer branches in

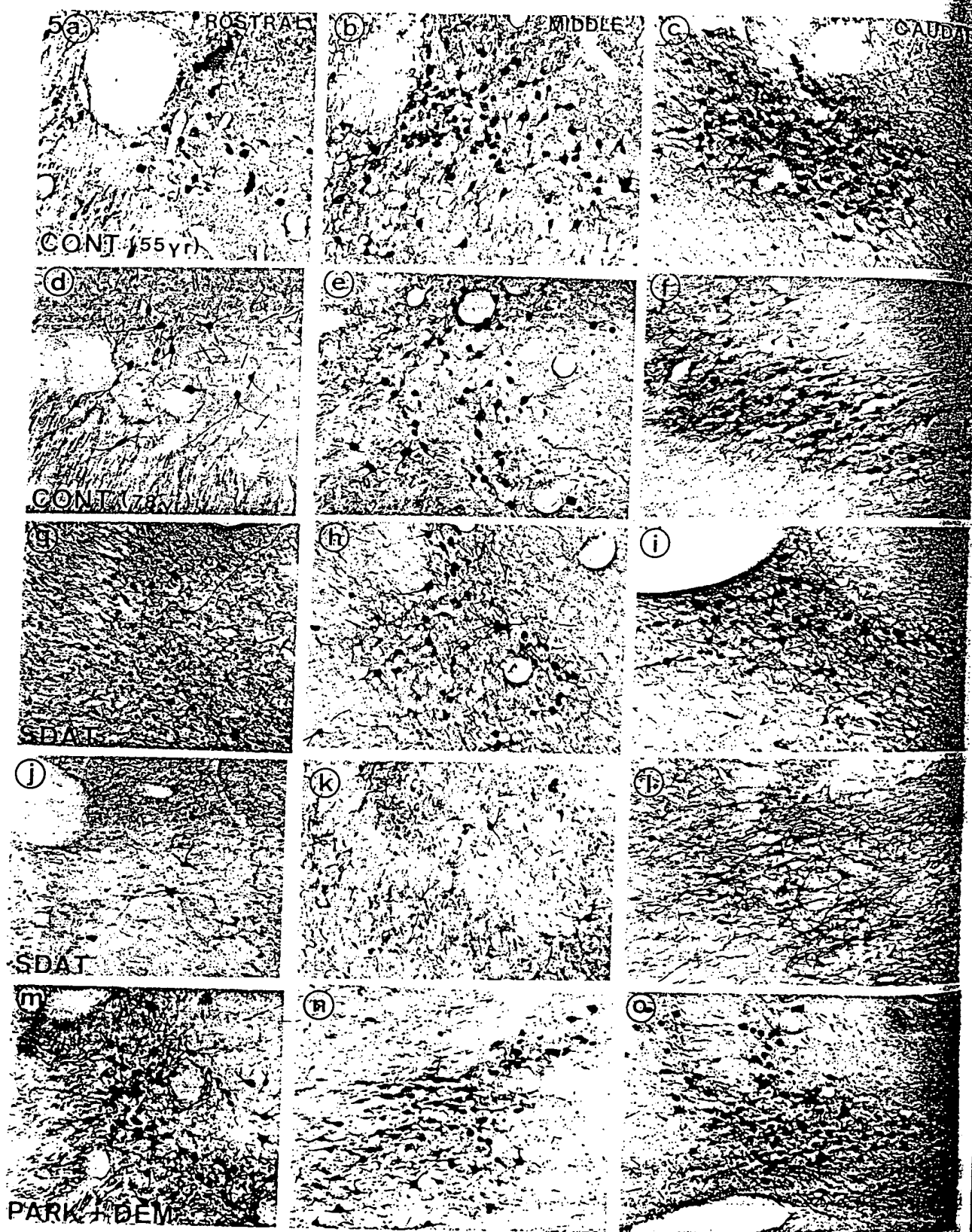

Figure 5

differentiation further. Recognition of the three subdivisions of the LC found in normal human adult brain was straightforward since their boundaries were defined by anatomical landmarks which remain unchanged in the disease. In controls, the rostral LC part extending from the first appearance of LC neurons to the decussation of the trochlear nerve, the middle part extending to the point where the anterior part of the mesencephalic trigeminal tract is no longer enveloped by the main body of the LC, and the caudal part extending to the caudal group of LC neurons in the main body of the LC were easily defined in all cases included in this study. Comparison of PAP and IGSS methods on adjacent series of sections of the same brainstem confirmed the equivalence of the two methods for demonstration of TH immunoreactivity. Since the IGSS method yielded higher contrast between specific reaction product and background and the PAP method allowed a better study of neuronal morphology, both were used for neuron counts and the PAP method was used for the details of neurons (Chan-Palay and Asan, '89).

Cases of SDAT

The degree of alterations with respect to both neuron morphology and cell numbers in the different cases of SDAT proved to be extremely variable, probably reflecting the extreme variability of the clinical disease in individual patients. Despite the variability of the changes, some features and changes were common to the majority of cases. An important aspect is that a low minimal test result or a minimal status of 0 in the patient correlated with severe destruction in catecholamine neurons in the LC.

LC neuron morphology. Six of the eight cases displayed alterations of cell morphology throughout the nucleus. In the remaining two cases neuronal change was restricted to the rostral part (cases #10 and 11). The basic classification into the cell groups LM, LB, SM, and SB was still possible (Fig. 1a-d). Even in the comparatively normal-appearing neurons, however, the somatic outlines were blurred and the dendrites were thicker and shorter than normal. Especially in the groups of larger cells, many neurons had swollen and misshapen cell bodies in which the nuclei were displaced to the periphery, causing bulges in the somatic outline (Figs. 1f, 2a,b). In cells of all classes, dendritic arbors were less branched, appeared foreshortened and gnarled, and often ended with large terminal diameters near their stem from the cell body (Fig. 2a-d). Immunoreactivity of the neurons varied within and between individuals. The majority of neurons displayed somewhat more intense immunoreactions than controls, but some neurons were weakly reactive. Fluorescence microscopy of the thioflavin S-stained sections showed that small neuritic plaques could be observed occasionally between the LC neurons (Fig. 1e).

Quantitative analyses

Somatic areas. Computer-assisted measurements of the somatic areas of TH-immunoreactive neurons of the different cell classes were carried out on selected sections of a paradigm case of SDAT (case #7). More than ten somata of neurons in each class were measured. Figure 3 and Table 2 show the mean values \pm standard deviation for the somatic areas of this case together with those of an age-matched control (case #3) and a case of PD (case #18).

Quantification confirmed the observation that the somatic areas in all classes were considerably larger than in controls (Table 2; significant on a 99% level, U-test). Measurements of cells of other cases confirmed these somatic size ranges.

Arbor parameters. Cells from each of the four classes from controls (Fig. 4a-d) and SDAT cases (Fig. 4e-h) were analysed for somatic areas and dendritic arbor length. Care was taken to ensure that the quality and intensity of immunoreactivity were comparable. Table 3 shows a typical result obtained for one set of cells from case #3 (control) and case #9 (SDAT). While the somatic areas of the neurons recorded were all larger than those of controls (between +37% and +60%), the total arbor length was extremely reduced in cells of all classes (between -63% and -75%). These quantitations confirmed the observation that the dendritic arborization in the neurons of SDAT cases was less extensive than in controls. Computer drawings of the SDAT neurons from all classes from which the quantitative measurements were calculated illustrated the typical alterations seen in this disease (compare Fig. 4a-d with 4e-h).

Nuclear morphology. The typical regional distribution, with scattered cells rostrally, more densely packed cells in the middle, and tightly clustered cells caudally, of the LC in age-matched controls (Fig. 5d-f; compare Chan-Palay and Asan, '89), was still recognizable in SDAT cases (Fig. 5g-i). In cases with extremely low cell numbers, however, the morphological characteristics of the different parts could not be distinguished any more because of the reduced cell densities (Fig. 5j-l). Alterations were generally most notable in the rostral, less so in the middle, and least in the caudal part of the LC. Plots of the computer recordings of sections from the three LC parts showed that compared to the controls (Fig. 6a-c) both the area of the LC and the cell density were extremely reduced in the rostral and middle parts of the LC in SDAT (Fig. 7a-c) while the caudal part was relatively spared. The subjective impression that the alteration of the LC in SDAT compared to the age-matched control was due to changes in neuron morphology and reduced dendritic arborization was documented by low-magnification camera lucida drawings of the LC (control: Fig. 6d-f; SDAT: Fig. 7d-f). More extraneuronal pigment was observed in the diseased loci, especially in the rostral part. In this region of the nucleus, the number of pigmented neurons that showed weak TH immunoreactivity was higher in SDAT cases than in controls. Few nonpigmented neurons displayed TH immunoreactivity in SDAT and the dendritic network surrounding the neurons was less extensive than in controls.

Axonal terminal fields. The density of TH-immunoreactive axons and axon terminals, which could be identified only with difficulty and in fragments, was less than in controls throughout the LCs, especially where cell loss was high.

Fig. 5. Low-magnification photomicrographs of TH-immunoreactive sections, showing the LC of one side at a rostral, middle, and caudal level in a younger (55 year; a-c) and an older (78 year; d-f) control, an SDAT case with comparatively little cell loss (g-i), an SDAT case with cell loss (j-l), and a PD case with dementia, L-dopa nonresponsive (m-o). (For a full description of the younger control case see text Chan-Palay and Asan, '89; please use for comparison with the other four cases). Note that the TH-immunoreactive neuronal morphology, the topographic localization of the neuronal changes, and the total numbers of remaining neurons in each region allow a clear diagnostic differentiation between the LC of controls, SDAT, and PD. PAP method. $\times 90$.



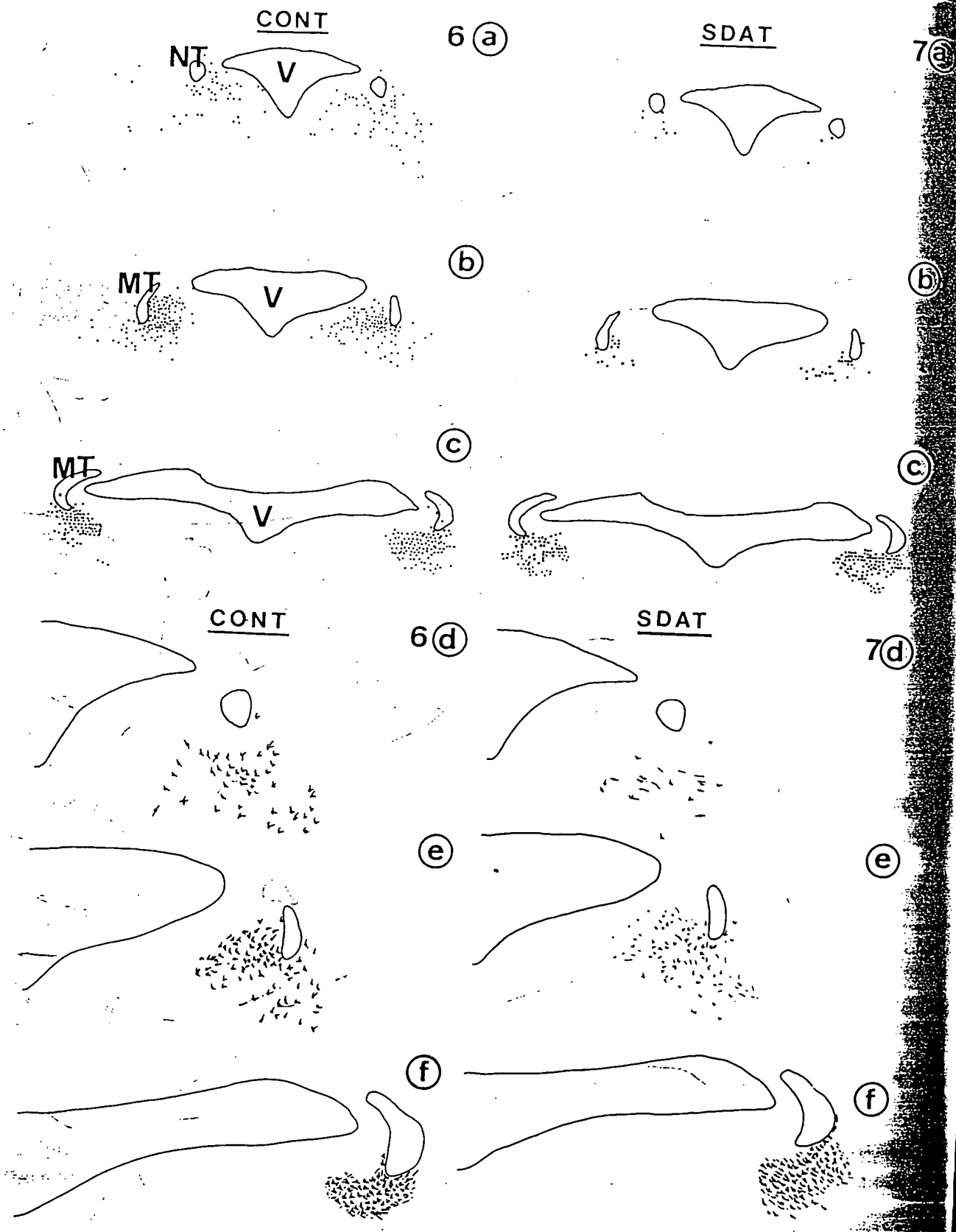

Figures 6 and 7

TABLE 4. Average Rostrocaudal LC Length, Standard Deviations (SD), and Mean Differences Between Left and Right LCs in Control (n = 10), SDAT (n = 8), and PD (n = 7) Cases

Diagnosis	mm		%	
	Length	SD	SD/length	Mean side-diff.
control	14.9	1.4	9.1	2.9
SDAT	13	2.2	16.7	3.7
PD	12.4	1.5	12.3	0.7

Quantitative analyses

Total length of the LC. The rostrocaudal length of the LC was determined in all eight SDAT cases. The average length was reduced from that in controls (13 and 14.9 mm respectively; Table 4) and the standard deviation of the values was higher (2.2 and 1.4 mm respectively), thus also indicating different degrees of alteration. Length differences of the LCs of left and right sides ranged from 0 to 15.2%, reaching higher values than in controls (mean side difference in SDAT 3.7%, in controls 2.9%).

Neuron numbers. In six of the eight cases (cases #4, 6, and 11), cell counts were done for the LCs of both sides of the brainstem and compared to average numbers of the age-matched control cases (Table 5). Differentiation of the cells according to their classes was carried out in three of these cases (cases #4, 8, and 9; Table 6). The cell loss (Table 5) compared to age-matched controls ranged from minimal (case #11; 3.5%) to extreme (case #7; 87.5%), with differences in cell counts between left and right sides ranging from 1.8% to 17.1% compared to 1.0–6.6% in the age-matched controls. In four of the six cases counted, the laterality differences were higher than in the age-matched controls. A distinction between the results from the two sexes could not be extracted from these data because of the fact that only one of the cases quantitated was male. In all cases, cell loss was extreme in the rostral part (more than 67% in five of the six cases); in the middle part the cell loss ranged from none (case #11; +6.9% of controls) to extremely high (case #7; -97.6%). The caudal part was generally least affected by cell loss (Table 5). In case #11, the cell number in the caudal part was considerably higher than in controls (12.7%).

The relative contribution of the different morphological classes of LC neurons varied greatly between the SDAT cases. In the rostral LC in cases #8 and 9 the contribution of the cells was about the same as in controls; their relative number was higher rostrally in case #4 and in the middle

and caudally in all cases. In cases #8 and 9 SM cells were more frequent than SB cells rostrally, gradually decreasing caudally, and became fewer than SB neurons in the caudal part. SM cells were more frequent than SB neurons throughout the LC in case #4 (Table 6).

Cases of Parkinson's disease

The LC from brains of patients in this group displayed extremely varying degrees of alterations. The results were analysed for the overall group as well as for the subgroups of P-D, P+D, and P+D/L-dopa nonresponsive.

Neuronal morphology. Typical for the majority of cases (cases #12–14, 17, and 18) was the especially dramatic cell destruction, rendering the cells of the different morphological classes barely recognizable. Cell bodies were rounded and misshapen with blurred somatic outlines. Dendrites were thin, short, and often gnarled, and some neurons seemed to be devoid of processes (Fig. 8a–d). Remnants of destroyed cells and masses of extraneuronal pigment were found in the neuropil surrounding the remaining LC neurons, which was almost devoid of the network of TH-immunoreactive fibers found in controls (Fig. 9a–c). Lewy bodies were found in many neurons (Fig. 9d). Occasionally, very well-preserved neurons could be found in completely destroyed neuropil. Immunoreaction product was extremely unevenly distributed within the neurons, and both intensely and very weakly reactive neurons could be found in the same area of the LC. The extreme neuronal alterations observed in the majority of cases gave the impression that the structural integrity of the neurons was destroyed. Such alterations were present throughout the entire loci in both P-D cases (#12 and 13), in both P+D/L-dopa nonresponsive cases (#17 and 18), and in one of the P+D cases (#14). In the P+D cases #15 and 16 extraneuronal pigment and signs of cell degeneration were observed mainly in the rostral part.

Quantitative analyses

Somatic areas. Computer-assisted measurements of somatic areas of cells that could be categorized into the four classes were carried out in case #18 (Fig. 3 and Table 2). More than ten somata were measured in each morphological class. The increase in somatic area compared to the control was notable, but not quite as high as in Alzheimer cases (not significant for LM class cells, significant on a 99% level for the other three classes; U-test). Measurements of cells of other cases confirmed somata to be in a similar size range.

Arbor parameters. Paradigm cells of each of the four classes typical for Parkinson cases of all three groups were analysed for somatic areas and dendritic arbor length, as described. Care was taken to choose comparably immunoreacted control and Parkinson cases (cases #3 and 14 respectively; Table 3). While the somata of the chosen cells were about the same as or larger than those of controls (-1.5% to +43%), the arbor length was even more reduced in the Parkinson than in the SDAT cells (between -69% and -82% of the control values), confirming the qualitative observations. The qualitative and quantitative observations on characteristic LC neuronal morphology were illustrated in the computer drawings of neurons of the different morphological classes (Fig. 4i–l).

Nuclear morphology. Excepting cases #15 and 16, the loci in all three groups of Parkinson cases were more severely altered than in SDAT. Masses of extraneuronal pigment and cell remnants were found throughout the

Fig. 6, 7. The distribution of TH-immunoreactive LC neurons in rostral (a,d), middle (b,e), and caudal (c,f) parts of an age-matched control (Fig. 6a–f) and an SDAT case (Fig. 7a–f). The plots from Fig. 6a–c and 7a–c have been made from the quantitative computer drawings of TH-immunoreactive neurons. The remaining figures from Fig. 6d–f and 7d–f were drawn by camera lucida from the same sections to show neuronal form and distribution. Outlines of morphological classes are marked in Figure 6a–c: V signifies the fourth class; NT, the trochlear nerve; and MT, the mesencephalic trigeminal tract. Note that the cell densities are reduced in the SDAT case compared to the control, especially in the rostral and middle parts. The caudal part is relatively spared from cell loss.



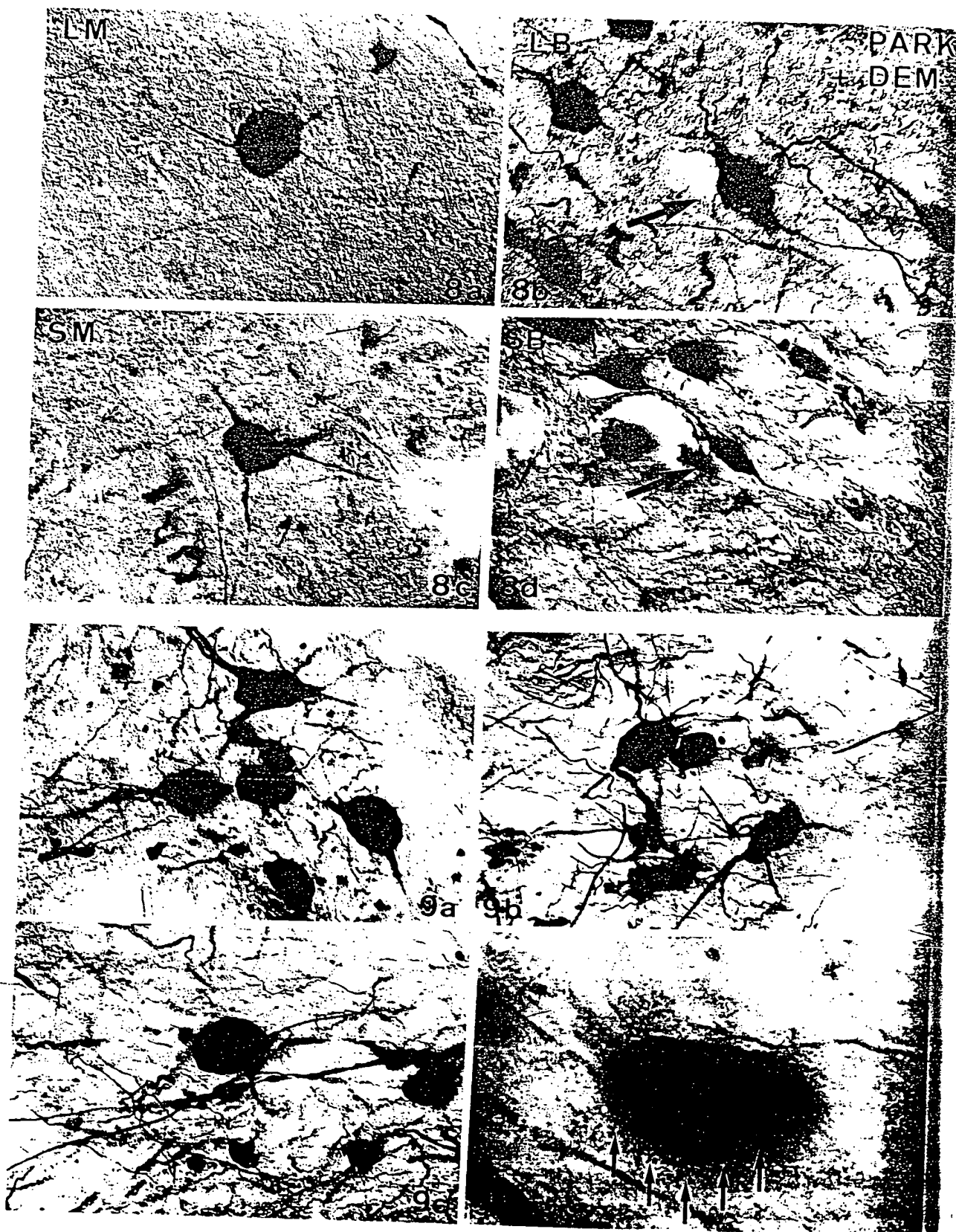

Figures 8 and 9

TABLE 5. Comparative Numbers (1×10^3) of the TH-Immunoreactive Neurons in the Rostral (Ro), Middle (M), and Caudal (C) Regions of the Loci Coerulei of Both Sides of the Brainstem of Controls (Ctr: Mean Values of Cases: 4, 6, and 7 With Standard Deviation, std), 6 Cases of SDAT, 7 Cases of PD—Two Without Dementia (P-D), Three With Dementia (P+D), and Two With Dementia, L-Dopa Nonresponsive (P+D/Dopa-)—and the % Loss of Neurons in the Diseased as Compared to the Mean Control Values

Case no.	Age	Sex	Ro	% neuron loss	M	% neuron loss	C	% neuron loss	Tot	% neuron loss
std			7.20 \pm 0.63		26.00 \pm 1.70		11.85 \pm 1.48		45.03 \pm 2.96	
SDAT (4)	71	f	0.33	-95.4	5.38	-79.3	3.97	-66.5	9.67	-78.5
SDAT (6)	74	f	1.43	-80.1	8.88	-65.8	8.52	-28.1	18.83	-58.2
SDAT (7)	77	f	0.22	-96.9	0.63	-97.6	4.8	-59.5	5.65	-87.5
SDAT (8)	78	m	5.13	-28.8	18.45	-29.0	10.39	-12.3	33.96	-24.6
SDAT (9)	78	f	0.98	-86.4	6.21	-76.1	10.93	-7.8	18.10	-69.8
SDAT (11)	85	f	2.34	-67.5	27.79	+6.9	13.35	+12.7	43.46	-3.5
-D (12)	76	f	5.17	-28.2	15.72	-39.5	10.23	-13.7	31.11	-30.9
-D (13)	85	f	2.13	-70.4	7.87	-69.7	2.63	-77.8	12.63	-72.0
PD (14)	83	f	2.18	-69.7	9.90	-61.9	11.19	-6.6	23.27	-48.3
+D (15)	85	m	4.40	-38.9	17.66	-32.1	10.26	-13.4	32.31	-28.2
+D (16)	90	m	3.05	-57.6	19.27	-25.9	10.84	-8.5	33.14	-26.4
+D/Dopa- (17)	79	m	0.68	-90.6	1.13	-95.7	0.72	-93.9	2.53	-94.4
+D/Dopa (18)	82	m	5.27	-26.8	9.92	-61.8	3.90	-67.1	19.08	-57.6

TABLE 6. Contribution of Cells of the Different Morphological Classes to the Total Counted Cell Population in the Rostral, Middle, and Caudal Regions of the Loci Coerulei of Both Sides of the Brainstem in Three Age-Matched Control Cases (Ctr), Three Cases of SDAT, and Two Cases of Parkinson's Disease, One Without Dementia (P-D) and One With Dementia, L-Dopa Nonresponsive (P+D/Dopa-)

Case #	Age	Sex	% ¹			
			LM	LB	SM	SB
ctrl						
1	78	f	8.6	7.3	57.1	26.9
2	79	m	8.2	5.6	48.3	37.9
3	83	f	6.1	5.3	64.0	24.6
SDAT						
4	71	f	31.8	12.1	30.3	25.8
8	78	m	7.7	8.2	52.9	31.2
9	78	f	8.2	4.6	67.0	20.1
-D						
12	76	f	4.6	2.1	82.2	11.1
+D/dopa-						
18	82	m	6.7	4.6	68.2	20.5
ctrl						
1	78	f	2.5	2.5	55.3	39.8
2	79	m	1.6	1.3	42.6	54.6
3	83	f	1.2	3.0	43.1	52.7
SDAT						
4	71	f	16.4	9.8	50.1	23.7
8	78	m	5.7	6.3	39.4	48.6
9	78	f	5.6	5.3	63.7	25.4
-D						
12	76	f	1.9	1.1	79.7	17.2
+D/dopa-						
18	82	m	4.5	4.6	53.1	37.9
ctrl						
1	78	f	1.0	2.5	30.9	65.6
2	79	m	0.7	1.7	31.6	66.0
3	83	f	0.8	2.3	24.3	72.6
SDAT						
4	71	f	13.6	13.5	42.6	30.3
8	78	m	6.2	7.4	28.0	58.4
9	78	f	2.8	6.2	40.2	50.8
-D						
12	76	f	1.8	1.5	67.5	29.2
+D/dopa-						
18	82	m	2.8	7.7	43.5	46.0

¹LM: multipolar, LM: large "bipolar," LB: small multipolar, SM: small "bipolar," SB.

Fig. 8. Individual TH-immunoreactive neurons of the LC in PD. Typical morphology of the four cell types (see text) is barely recognizable. Cell bodies are swollen and plump and dendrites extremely thin. a: Large multipolar (LM). b: Large "bipolar" (LB; arrow). c: Small multipolar (SM). d: Small "bipolar" (SB; arrow) neuron. PAP method. $\times 450$.

Fig. 9. Groups of TH-immunoreactive neurons in the LC in PD. a-c: Typical alterations of neuronal morphology (see text), cell remnants, extraneuronal pigment in the neuropil surrounding the neurons. d: TH-immunoreactive neuron within the LC in PD with Lewy inclusions (arrows). PAP method. a-c, $\times 450$. d, $\times 950$.

entire nuclei. In all cases, especially in the rostral parts of the LCs, the number of pigmented, nonimmunoreactive neurons was higher than in controls. Cell loss was apparent in all cases but appeared to differ regionally within individual cases as well as between cases. In areas of decreased neuron densities a reduction in the dendritic network in the locus area was also observed.

In both P-D cases (#12 and 13) a high degree of neuronal degeneration was apparent. The cell densities were moderately reduced from normal in case #12 and extremely reduced in case #13. The computer plots of sections from the different LC parts of case #12 (Fig. 10a-c) showed that the general morphological characteristics of the different LC parts were still recognizable. Low-magnification camera lucida drawings of the neurons documented that the visual impression of the altered LC morphology compared to the age-matched control was due to the reduced dendritic arborization (Fig. 10d-f).

In the P+D cases, the degree of alteration also varied considerably. Case #14 showed severe cell degeneration throughout the LC, whereas in cases #15 and 16 mainly the rostral parts were affected by neuron degeneration and showed more extraneuronal pigment than observed in the controls. In all three cases, cell densities were reduced especially in the rostral and middle parts.

The two cases of L-dopa nonresponsive P+D (cases #17 and 18) showed extreme neuronal alterations. While neuron loss was moderate in case #18, with the greatest reduction in cell density caudally (Figs. 5m-o, 11a-c, and 11d-f), few neurons remained in the loci of case #17.

Axonal terminal fields. In the severely destroyed loci of the majority of cases of PD it was not possible to recognize any TH-immunoreactive axonal elements. In those cases where the morphology was less altered, TH-immunoreactive axons and axon terminals could be identified only with difficulty and in fragments, and, where recognized, were generally fewer than in controls.

Quantitative analyses

Total length of the LC nucleus. On the average, the LCs in the PD cases were shorter than in controls (12.4 and 14.9 mm respectively; Table 4). The standard deviations were almost equally high (1.5 and 1.4 respectively). This suggests that the interindividual variations in length were not as great as in SDAT cases and that in all Parkinson cases the

PARK

10(a)

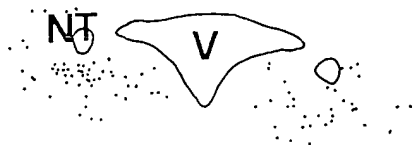

PARK + D

11(a)



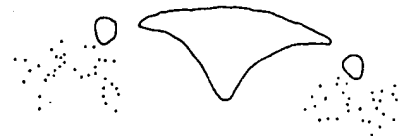

(b)



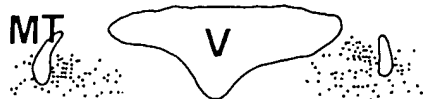

(b)



(c)



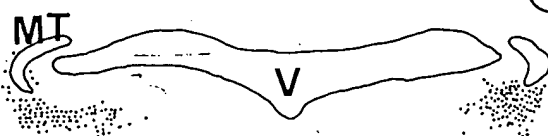

(c)

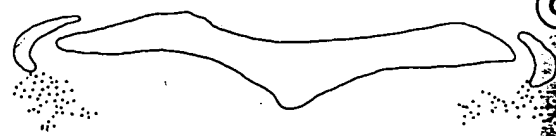

PARK

10(d)

PARK + D

11(d)



(e)



(e)



(f)



(f)



Figures 10 and 11

lengths were shorter than in the controls. Differences in length between left and right LCs were insignificant (mean difference 0.7% compared to 2.9% in controls).

Neuron numbers. Counts of all TH-immunoreactive LC neurons in both sides of the brainstem were done in four of the PD cases (cases #12, 15, 16, and 18). In cases #13, 14, and 17, in which the LC was damaged on one side due to technical difficulties, an estimation of total cell numbers was made on the basis of the cell counts of the locus of the other side and the cell counts in previous or following serial sections (see Materials and Methods). In these cases, laterality differences between neuron numbers of left and right LCs were not calculated. The approximate cell loss for all cases compared to the average of three age-matched controls was then calculated (Table 5). The impression of cell loss in all cases was verified, ranging from 26.4% to 94.4% (Table 5). Differences in neuron numbers between right and left LCs of those cases in which both LCs were counted were somewhat higher than in controls (1.0–6.6%), ranging from 5% to 11.9%. The two Parkinson cases without dementia (P–D) displayed very different results. One case (case #12) presented moderate cell loss (30.9%) with moderate reduction rostrally (28.2%), more in the middle (39.5%), and less caudally (13.7%). The other P–D case (case #13) showed considerable loss (72%) with almost equally high reductions in all regions (70.4%, 69.7%, and 77.8% in rostral, middle, and caudal parts respectively). In all three Parkinson with dementia (P+D) cases (cases #14, 15 and 16), cell loss was moderate to medium high (26.4–48.3%). Reduction was higher rostrally (38.9–69.7%) than in the middle (25.9–39.9%), and lower caudally (5.6–13.4%). In the two Parkinson with dementia cases that were nonresponsive to L-dopa treatment (cases #17 and 18), cell loss was considerable to severe (57.6% and 94.4%). In case #18 cell loss was high caudally (67.1%), less in the middle (61.8%), and moderately rostrally (26.8%). Reduction was almost equally high in regions in case #17 (90.6%, 95.7%, and 93.9% in rostral, middle, and caudal parts respectively).

In two of the seven cases (cases #12 and 18), cell differences were carried out (Table 6). The percent contribution of large and small cells appeared to be similar to those controls in case #12 and in the rostral part of case #18, but in the middle and caudal parts of case #18 the relative number of large cells was higher than in controls. Because of degree of cell destruction, however, we hold the numbers relative counts of the different cell classes as tentative use of the difficulty in recognizing cell form in end-stage disease. Alterations in the disease, especially in the loss of small cells, were indicated in case #12 by the relatively large number of small multipolar, i.e., round cells

throughout the LC of this case. Many of the small round cells showed signs of degeneration, i.e., loss of dendrites, Lewy bodies, and blurred or irregular somatic outlines.

Three dimensional reconstructions

Neuronal distribution (Fig. 12a–f). The three-dimensional reconstructions with dots differently coloured representing the neurons of the four morphological classes (LM: magenta; LB: green; SM: red; SB: yellow) facilitated visual presentation of the characteristics of the LCs of each case studied. Reconstructions of the three-dimensional distribution of LC cells of one young control (Fig. 12a) and one older, age-matched control (Fig. 12b); two paradigm SDAT cases, one mild (Fig. 12c) and one severe (Fig. 12d); and two Parkinson cases, one without dementia (Fig. 12e) and one with dementia, L-dopa nonresponsive (Fig. 12f), illustrated the typical alterations as we have described in the text. The details given in the previous paper (Chan-Palay and Asan, '89) on the reduced neuron densities in the rostral and middle parts of the LCs of the older adult control brain (case #1; Fig. 12b) compared to the younger (Fig. 12a) were seen in the reduction in density and the change of colour of dots. In the two SDAT cases (case #7, Fig. 12c; case #9, Fig. 12d) the LCs of both sides were decreased in length, with the rostral end of the nucleus being notably shortened. Cell density was reduced throughout the locus, most notably in the rostral and middle parts. The thinning out of cells represented by the reduction in dots was most obvious rostrally in the large cells coded magenta. In the Parkinson case without dementia (case #12, Fig. 12e), cell density was only moderately reduced, but the predominance of small multipolar cells was indicated by the colour change to a predominance of red throughout the LC. In the Parkinson case with dementia, L-dopa nonresponsive (case #18, Fig. 12f), reduction in cell density was obvious, occurring mainly caudally.

Solid reconstruction (Fig. 13a,b). The solid model of the LCs (green and red) of a control (case #1, Fig. 13a) with the fourth ventricle (white) was to be compared with that of an SDAT case (case #7, Fig. 13b). The alterations of the rostral and middle regions, in particular shrinkage and foreshortening, of the LCs of both sides (green and red) in the SDAT case were well illustrated. While the ventricular space was widened in the SDAT case, the lengths and areas of the entire LCs were considerably reduced, thus leading to a shrunken volume of the LCs of left (green) and right (red) sides compared to the control.

DISCUSSION

The present study sought to provide detailed information about alterations occurring in the brainstem nucleus locus coeruleus in two neurodegenerative diseases involving dementia—the senile dementia of the Alzheimer type (SDAT) and Parkinson's disease (PD). In order to properly document the relationships between the LC-NE system and the degree and specific type of dementia, the cases in this study had been closely observed during prolonged hospitalization. The cognitive performance of each patient had been previously assessed in psychometric tests. We have distinguished three groups of PD patients: one without features of dementia, one with dementia in which the patient's motor symptoms responded well to L-dopa treatment, and one in which in addition to motor disorders nonresponsive to L-dopa treatment, a fulminant progressive dementia was a prominent feature.

10, 11. The distribution of TH-immunoreactive LC neurons in 1 (a,d), middle (b,e), and caudal (c,f) parts of a PD case without dementia (Fig. 10a–f) and one with dementia, L-dopa nonresponsive (11a–f). The plots from Figures 10a–c and 11a–c and the camera drawings from Figures 10d–f and 11d–f were done as described in legend of Figures 6 and 7, and the outlines of the fourth ventricle and trochlear nerve (NT), and the mesencephalic trigeminal tract are marked in Figure 10a–c. Compare also to the plots and camera drawings of the control case (Fig. 6) and the SDAT case (Fig. 7). Note that the cell densities are reduced from normal mainly rostrally in the middle in the PD case without dementia, and in all parts of the PD case with dementia, L-dopa nonresponsive. The neurodegeneration present throughout the LCs in both PD cases is most obvious in the camera lucida drawings.

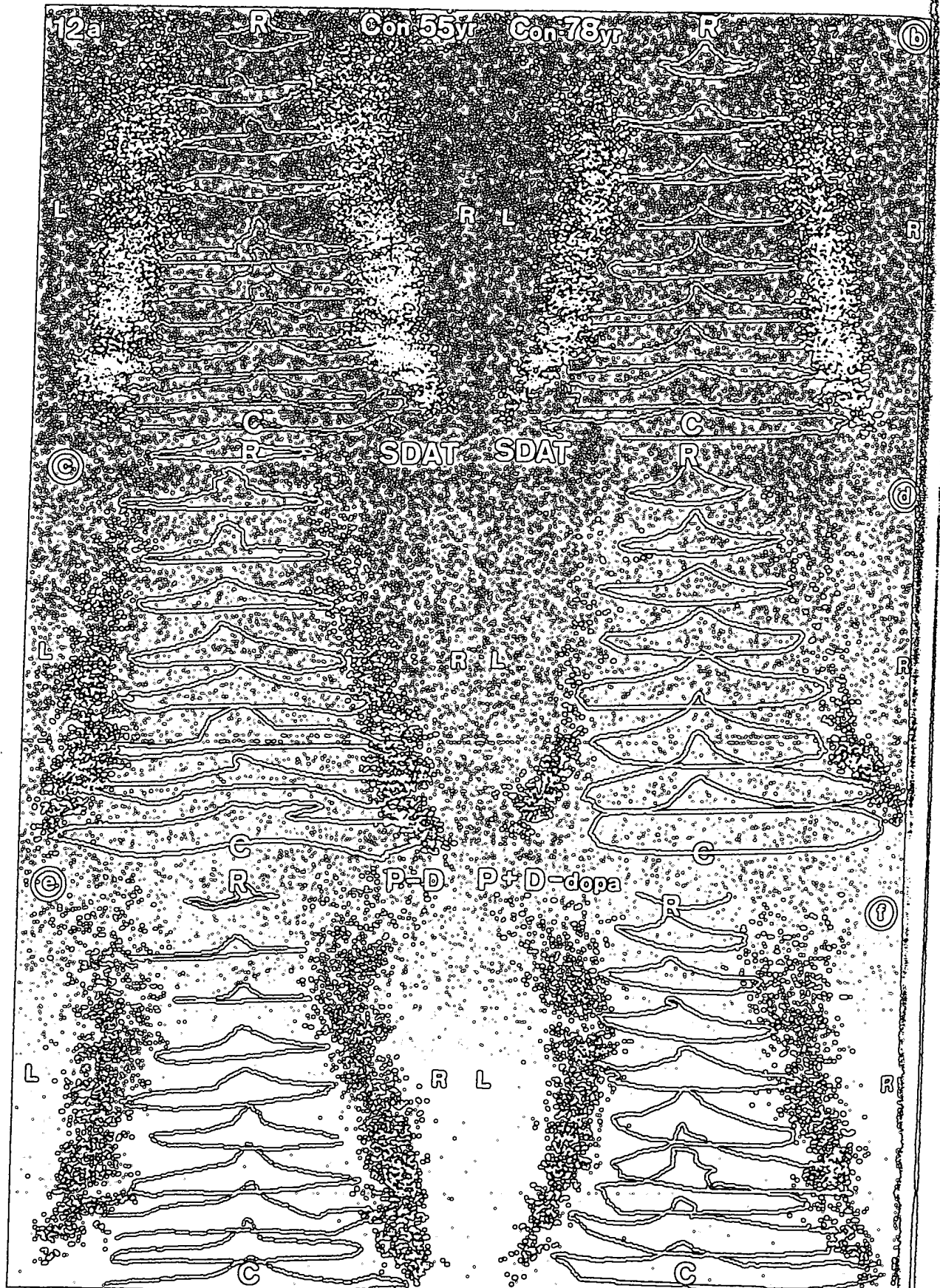

Figure 12

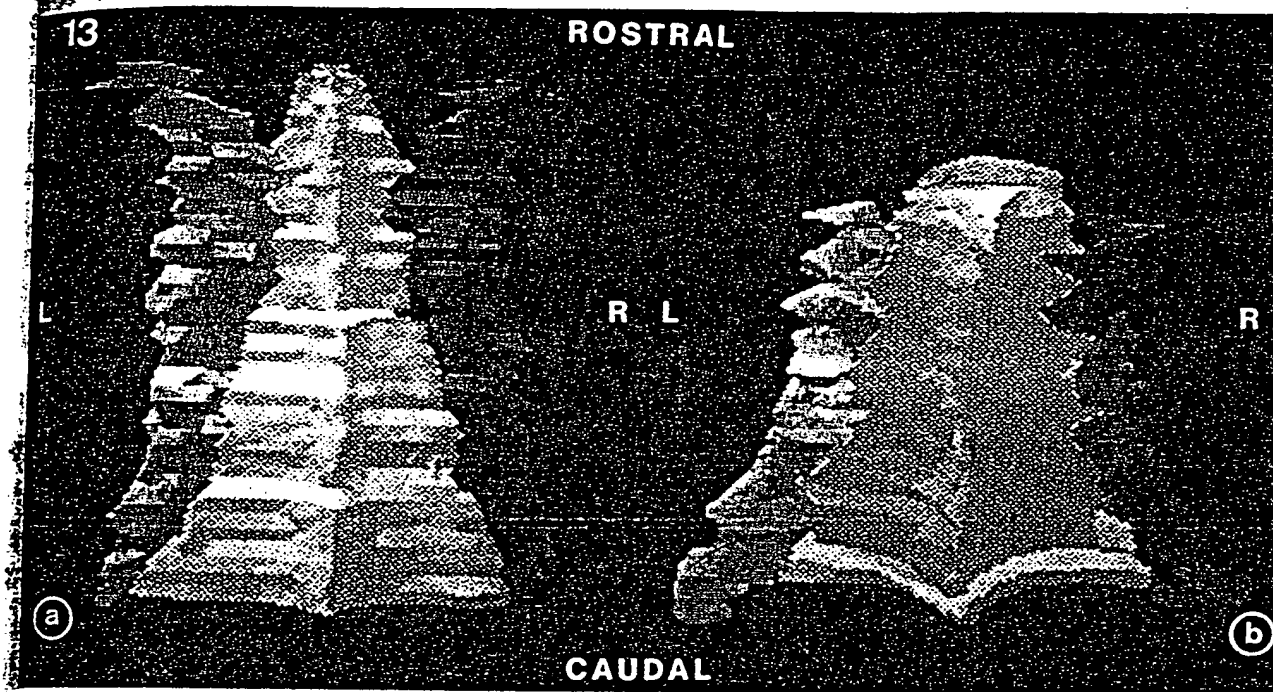

Fig. 13. Three-dimensional computer reconstruction in solid form of the fourth ventricle and the loci of left and right LC in (a) an older control case, 78 year, case #1, and (b) an SDAT case, 77 year, case #7. The reconstruction is viewed from dorsal, shifted in a 25° angle from the plane of the figure. Orientations rostral and caudal and left and right are

defined. The green colour denotes the solid reconstruction of the LC on the left and the red the LC on the right brainstem side. The ventricle is shown in semitransparent white. The changes in SDAT, i.e., shorter nuclear length, cell loss particularly in the rostral part, smaller LC, and enlarged ventricle, are clearly documented.

The LC in SDAT

The reduction of neuron numbers, total LC length, and morphological changes of individual neurons ranged from moderate to extreme in the different cases. In the classical SDAT cases characterised by clinicians and neuropathologists (#4, 7, 9) the pattern of typical alterations included a severe alteration in individual neuron morphology, suggest-

ing a defect in cytoskeletal integrity. This is in accordance with the findings of neuritic disruption due to abnormal cytoskeletal proteins demonstrated with monoclonal antibodies both in neurons containing neurofibrillary tangles and in nontangle-bearing neurons (Selkoe, '87). These alterations are present generally throughout the nucleus, but particularly rostrally. Nuclear length is reduced because of the foreshortening at the rostral tip. Extraneuronal pigment and extremely weakly immunoreactive pigmented cells are more numerous than in age-matched controls, and neuron numbers are reduced. A topographical arrangement of cell loss is evident in the LC, affecting rostral, middle, and caudal parts by order of decreasing intensity (Lockhart et al.,

Fig. 12. Three-dimensional computer reconstruction in colour of the LC of (a) a younger control case, 55 year (for full description see text); (b) an older control case, 78 year, case #1; (c) a case of mild SDAT with comparatively little cell loss, 78 year, case #4; (d) a severe SDAT case with extreme cell loss, 77 year, case #7; (e) a PD case without dementia, 76 year, case #12; and (f) a PD case with dementia, L-dopa nonresponsive, 82 year, case #18. The reconstruction is viewed from dorsal, shifted in a 25° angle from the plane of the figure. R and C on the top and bottom of each figure signify the rostral and caudal tip of the LC and R and L on the sides the right and left LC. The outline of the fourth ventricle (blue) is drawn on every fourth section, and each TH-immunoreactive neuron on all the recorded sections is marked by a coloured dot, the colours signifying the different morphological classes: LM: magenta; LB: green; SM: red; SB: yellow. Note the cell loss which occurs mainly in the rostral part of the older control case (b) compared to the younger control case (a). Note also the high neuronal loss present predominantly in the rostral and middle parts in both SDAT cases c and d. In the PD case with dementia/L-dopa nonresponsive (f) cell loss is present throughout the nucleus. The colour change to LM and LB cells is most obvious in the PD case without dementia (e).

TABLE 7. Summary of the Number (1×10^3) of TH-Immunoreactive Neurons and % Loss of Neurons in Loci Coerulei of Age-Matched Controls, Patients With Alzheimer's Dementia, and Parkinson's Disease Without and With Dementia, and With Dementia, L-Dopa Nonresponsive

Case	Age	Sex	Neuron no.	% neuron loss
Control	79	m	47.5	
Control	78	f	40.9	
SDAT	78	m	34.0	-24.6
SDAT	74	f	18.8	-58.2
SDAT	77	f	5.7	-87.5
P-D	76	f	31.1	-30.9
P+D	83	f	23.3	-48.3
P+D/L-dopa non-resp.	79	m	2.5	-94.4

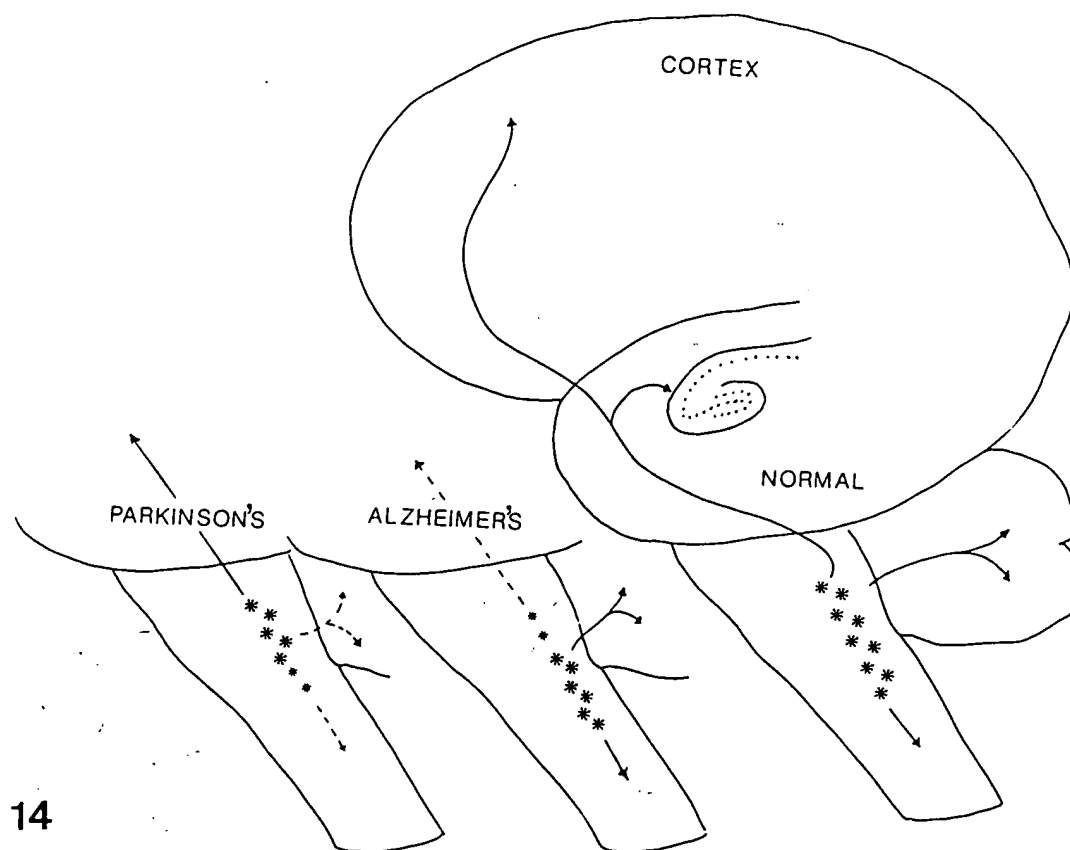

Fig. 14. Summary diagram to illustrate the changes in LC catecholamine neurons in PD and SDAT in comparison to the age-matched control. In SDAT the neuron loss is rostrally, thereby involving the projections of these neurons to the hippocampus and neocortex. In PD the

neuron alterations and loss are greater in the middle and caudally, leaving the neocortical projections from rostrally less affected than those to the cerebellum and spinal cord.

'84; Marcyniuk et al., '86; Ingram et al., '87a,b). In the majority of cases, laterality differences in neuron numbers are higher than in controls. Since the cells remaining are larger in somatic size in the middle and caudal parts than in controls, we surmise that the individual neurons undergo soma swelling and arbor reduction; this may be due to the disintegration of the cytoskeleton, or to a chromatic reaction due to a loss of axons in the cortical projection areas. If the topographical organization of the LC postulated for animals (Mason and Fibiger, '79; Loughlin et al., '82) holds true also for humans, then the variation of alteration in the different parts of the LC may suggest that there may be a correlation with neuropathological changes in the projection area of these neurons in the neocortex. In a recent study it has been demonstrated that some LC neurons in the human contain neuropeptides (Chan-Palay et al., '89), which seem to survive better in SDAT, thus suggesting a differential susceptibility or preservation of LC neurons.

The LC in Parkinson's disease

The degree of LC degeneration was found to be extremely variable, both within the Parkinson's group as a whole and within each of the subgroups. However, some features common to most of the cases could also be recognized. LC neuron loss and degeneration are severe, with the occurrence of Lewy inclusions and extraneuronal pigment, swelling of somata and loss of dendritic arbors, irregular immunoreactions, and blurred cell outlines; the changes are more severe than in SDAT. Because of the neuronal degeneration, in most cases, categorization of neurons into the different morphological classes was difficult. Generally, the remaining neurons are recognizable as small cells tend to be round, denuded of dendrites and axons. In areas of cell loss the distribution of large cells is greater than normal. The length of the LC is reduced, and the alterations detailed occurring in cases rostrally, and in most cases throughout the

nucleus. In PD cases, the middle and caudal parts are more severely affected than in SDAT. Interestingly, there are differences in the degree of regional neuronal loss within the subgroups. P+D cases have greater loss rostrally than in the middle part and are almost entirely spared from reduction caudally. In the P+D/L-dopa nonresponsive cases, the caudal part is severely affected with better preservation rostrally. The two P-D cases differ considerably in their comparative degree of cell loss; caudally, reduction of neuron numbers is extreme in one and almost negligible in the other case. Both display considerable cell loss in the middle part compared to rostrally.

The findings and conclusions of this study are summarized in Table 7 and Figure 14. In SDAT and PD, catecholamine neuron numbers in the LCs of both sides are reduced. These reductions are topographically arranged. In the brains of SDAT cases the loss is greatest rostrally. In the PD group of patients, the catecholamine neurons of the LC are more severely affected in the middle and caudally than in SDAT. In the demented, L-dopa nonresponsive PD patients, cell loss is high overall in the LC, but particularly caudally. The lowest count of catecholamine LC neurons was encountered in a patient in the P+D/L-dopa nonresponsive category. Assuming that a topographical arrangement of LC neurons exists in man as has been reported for experimental animals (Mason and Fibiger, '79; Loughlin et al., '82), then the neuron loss and/or destruction in the rostral parts of the LC in SDAT and P+D might suggest a significant loss in neocortical and hippocampal NE innervation. The loss in the caudal parts of the LC might suggest a reduced NE innervation in the spinal cord, the cerebellum, and areas other than the neocortex. Severe overall reduction in P+D/L-dopa nonresponsive cases suggests impairment of all regions innervated by the LC neurons, thus supporting the observation that these cases suffer from a fulminant rapidly progressive dementia. The LC changes that we report here may not be the primary cause of the cognitive disorders but may explain the clinical symptomatology, i.e., lack of alertness and vigilance, functions found to be especially reduced in PD patients. Moreover, we have reported significant LC cell loss in depression without dementia (43%, Chan-Palay and Asan, '89). This is comparable to the cell losses encountered in mild to severe cases of SDAT and in cases of Parkinson's disease with and without dementia. The presence of depression in SDAT and Parkinson's with dementia patients is accompanied by the greatest loss of LC neurons (see also Ross et al., '87, for depression in DAT).

These immunocytochemical findings allow us to report: changes in LC catecholamine neuron morphology; the topographic distribution of the neurons with these alterations; and the number of neurons destroyed in each dementing disease which clearly differentiate between the controls, SDAT cases, and those in the Parkinson's disease group. These changes are consistent enough to suggest diagnoses of these conditions on the basis of the TH-immunoreactive material. We have since applied this new capability to diagnostic use in succeeding postmortem cases. In combination with clinical information, psychometric test results, and macro- and microneuropathology this additional diagnostic tool based on TH immunocytochemistry has clarified the postmortem decision of diagnosis for several difficult cases, especially those involving a mixture of SDAT and PD symptomatology.

ACKNOWLEDGMENTS

We thank M. Höchli, B. Jentsch, and J. Küng for excellent assistance, Dr. W. Lang for the postmortem material and the counts of neuritic plaques and neurofibrillary tangles, and Dr. A. Wettstein and the doctors of the Zürich nursing hospitals (Krankenhäuser) for the neurological and psychometric tests on many of the 1987/88 group of patients. We thank the Sandoz Foundation for Gerontological research, the Geigy Jubiläums Stiftung, and Astra Research for generous support. E.A. was supported by the Jubiläums Funds, University of Würzburg, Federal Republic of Germany, for 6 months during her postdoctoral training period on leave from the Anatomy Institute, University of Würzburg.

LITERATURE CITED

- Arai, H., K. Kosaka, and R. Iizuka (1984) Changes of biogenic amines and their metabolites in postmortem brains from patients with Alzheimer-type dementia. *J. Neurochem.* 43:388-393.
- Boller, F. (1985) Parkinson's disease and Alzheimer's disease: Are they associated? In J.T. Hutton and A.D. Kenny (eds): *Senile Dementia of the Alzheimer Type. Neurology and Neurobiology series.* V. Chan-Palay and S.L. Palay (ser. eds). New York: Alan R. Liss, Inc., Vol. 18, pp. 119-129.
- Boller, F., T. Mizutani, U. Roessmann, and P. Gambetti (1980) Parkinson's disease, dementia, and Alzheimer's disease: Clinicopathological correlations. *Ann. Neurol.* 7:329-335.
- Bondareff, W., C.Q. Mountjoy, and M. Roth (1982) Loss of neurons of origin of the adrenergic projection to cerebral cortex (nucleus locus coeruleus) in senile dementia. *Neurology* 32:164-168.
- Caltagirone, C., C. Masullo, N. Benedetti, and G. Gainotti (1985) Dementia in Parkinson's disease: Possible specific involvement of the frontal lobes. *Int. J. Neurosci.* 26:15-26.
- Cash, R., M. Ruberg, R. Raisman, and Y. Agid (1984) Adrenergic receptors in Parkinson's disease. *Brain Res.* 322:269-275.
- Chan-Palay, V. (1988) Galanin hyperinnervates surviving neurons of the human basal nucleus of Meynert in dementias of Alzheimer's and Parkinson's disease: A hypothesis for the role of galanin in accentuating cholinergic dysfunction in dementia. *J. Comp. Neurol.* 273:543-557.
- Chan-Palay, V., and E. Asan (1989) Alterations in catecholamine neurons of the locus coeruleus in senile dementia of the Alzheimer type and in Parkinson's disease with and without dementia. *J. Comp. Neurol.* 286:000-000.
- Chan-Palay, V., W. Lang, Y.S. Allen, U. Haesler, and J.M. Polak (1985) II. Cortical neurons immunoreactive with antisera against neuropeptide Y are altered in Alzheimer's type dementia. *J. Comp. Neurol.* 238:382-390.
- Chan-Palay, V., W. Lang, U. Haesler, C. Köhler, and G. Yasargil (1986) Distribution of altered hippocampal neuron and axons immunoreactive with antisera against neuropeptide Y in Alzheimer's type dementia. *J. Comp. Neurol.* 248:376-394.
- Chan-Palay, V., B. Jentsch, W. Lang, and E. Asan (1989) Distribution of neuropeptide Y (NPY), C-terminal flanking peptide of NPY (C-PON), and galanin and coexistence with catecholamines in the locus coeruleus of normal human, Alzheimer's dementia and Parkinson's disease brains. *Dementia* (in press).
- Cummings, J.L., and D.F. Benson (1984) Subcortical dementia. Review of an emerging concept. *Arch. Neurol.* 41:874-879.
- Direnfeld, L.K., M.L. Albert, L. Volicer, P.J. Langlais, J. Marquis, and E. Kaplan (1984) Parkinson's disease. The possible relationship of laterality to dementia and neurochemical findings. *Arch. Neurol.* 41:935-941.
- Foote, S.L., F.E. Bloom, and G. Aston-Jones (1983) Nucleus locus ceruleus: New evidence of anatomical and physiological specificity. *Physiol. Rev.* 63:844-914.
- Gaspar, P., and F. Gray (1984) Dementia in idiopathic Parkinson's disease. *Acta Neuropathol. (Berl.)* 64:43-52.
- Greenfield, J.G., and F.D. Bosanquet (1953) The brain stem lesions in parkinsonism. *J. Neurol. Neurosurg. Psychiatr.* 16:213-226.
- Hakim, A.M., and G. Mathieson (1979) Dementia in Parkinson disease: A neuropathologic study. *Neurology* 29:1209-1214.
- Huber, S.J., and G.W. Paulson (1985) The concept of subcortical dementia. *Am. J. Psychiatry* 142:1312-1317.

- Huber, S.J., E.C. Shuttleworth, G.W. Paulson, M.J. Bellchambers, and L.E. Clapp (1986) Cortical versus subcortical dementia. Neuro-psychological differences. *Arch. Neurol.* 43:392-394.
- Ingram, V.M., J.H. Koenig, C.H. Miller, H.M. Moore, B. Blanchard, and D.E. Parry (1987a) The locus coeruleus: Computer-assisted 3-dimensional analysis of degeneration in Alzheimer's and Down's diseases. In R.J. Wurtman, S.H. Corkin, and J.H. Growdon (eds): *Alzheimer's Disease: Advances in Basic Research and Therapies*. CBSM, Cambridge: pp. 435-440.
- Ingram, V.M., Z. Aslamy, S. Jhaveri, C.H. Miller, H.M. Moore, B.J. Blanchard, and D.E. Parry (1987b) Neuropathology in Alzheimer's and Down's diseases: The locus coeruleus. *Soc. Neurosci.* 13:11 (Abstr. 7.12).
- Iversen, L.L., M.N. Rossor, G.P. Reynolds, R. Hills, M. Roth, C.Q. Mountjoy, S.L. Foote, J.H. Morrison, and F.E. Bloom (1983) Loss of pigmented dopamine- β -hydroxylase positive cells from locus coeruleus in senile dementia of Alzheimer's type. *Neurosci. Lett.* 39:95-100.
- Jellinger, K. (1987) Neuropathological substrates of Alzheimer's and Parkinson's disease. In R.J. Wurtman, S.H. Corkin, and J.H. Growdon (eds): *Alzheimer's Disease: Advances in Basic Research and Therapies*. Boston: pp. 108-120.
- Lieberman, A., M. Dziatolowski, M. Kupersmith, M. Serby, A. Goodgold, J. Korcin, and M. Goldstein (1979) Dementia in Parkinson disease. *Ann. Neurol.* 6:355-359.
- Lockhart, M.P., C.J. Gibson, and M.J. Ball (1984) Topographical loss of locus coeruleus cells in Alzheimer's disease. *Soc. Neurosci.* 10:995 (Abstr. 292.6).
- Loughlin, S.E., S.L. Foote, and J.H. Fallon (1982) Locus coeruleus projections to cortex: Topography, morphology and collateralization. *Brain Res. Bull.* 9:287-294.
- Mann, D.M.A., and P.O. Yates (1983) Pathological basis for neurotransmitter changes in Parkinson's disease. *Neuropathol. Appl. Neurobiol.* 9:3-19.
- Mann, D.M.A., and P.O. Yates (1986) Neurotransmitter deficits in Alzheimer's disease and in other dementing disorders. *Hum. Neurobiol.* 5:147-158.
- Mann, D.M.A., P.O. Yates, and J. Hawkes (1982) The noradrenergic system in Alzheimer and multiinfarct dementias. *J. Neurol. Neurosurg. Psychiatr.* 45:113-119.
- Mann, D.M.A., P.O. Yates, and J. Hawkes (1983) The pathology of the human locus coeruleus. *Clin. Neuropathol.* 2:1-7.
- Mann, D.M.A., P.O. Yates, and B. Marcyniuk (1984) Monoaminergic neurotransmitter systems in presenile Alzheimer's disease and in senile dementia of Alzheimer type. *Clin. Neuropathol.* 3:199-205.
- Marcyniuk, B., D.M.A. Mann, and P.O. Yates (1986) Loss of nerve cells in locus coeruleus in Alzheimer's disease is topographically arranged. *Neurosci. Lett.* 64:247-252.
- Mason, S.T., and H.C. Fibiger (1979) Regional topography within noradrenergic locus coeruleus as revealed by retrograde transport of horseradish peroxidase. *J. Comp. Neurol.* 187:703-724.
- Mayeux, R., Y. Stern, J. Rosen, and F. Benson (1983) Is "subcortical dementia" a recognizable clinical entity? *Ann. Neurol.* 14:278-283.
- Mitchell, I.J., A.J. Cross, M.A. Sambrook, and A.R. Crossman (1985) Site of the neurotoxic action of 1-methyl-4-phenyl-1,2,3,6-tetrahydropyridine in the macaque monkey include the ventral tegmental area and the locus coeruleus. *Neurosci. Lett.* 61:195-200.
- Mölsä, P.K., R.J. Marttila, and U.K. Rinne (1984) Extrapyramidal signs in Alzheimer's disease. *Neurology* 34:1114-1116.
- Olszewski, J., and D. Baxter (1954) *Cytoarchitecture of the Human Brainstem*. Philadelphia: Lippincott, pp. 170-173.
- Palmer, A.M., P.T. Francis, D.M. Bowen, J.S. Benton, D. Neary, D.M. Mann, and J.S. Snowden (1987) Catecholaminergic neurones associated with ante-mortem in Alzheimer's disease. *Brain Res.* 414:365-375.
- Ross, C.A., R.M. Zweig, J.C. Hedreen, C. Steele, D.L. Price, and M.F. Folsom (1987) Pathology in the locus coeruleus and depression in Alzheimer's disease. *Soc. Neurosci.* 13:1463 (Abstr. 408.9).
- Selkoe, D.J. (1987) Deciphering Alzheimer's disease: The pace quickens. *Trends Neurosci.* 5:181-184.
- Tomlinson, B.E., D. Irving, and G. Blessed (1981) Cell loss in the locus coeruleus in senile dementia of Alzheimer type. *J. Neurol. Sci.* 49:419-428.
- Van Dongen, P.A.M. (1981) The human locus coeruleus in neurology and psychiatry. *Prog. Neurobiol.* 17:97-139.
- Wettstein, A., J. Brühwiler, and H. Meles (1986) Morbus Parkinson und Demenz. *Der informierte Arzt. Gazette Med.* 14:54-58.
- Whitehouse, P.J. (1986) The concept of subcortical and cortical dementia: Another look. *Ann. Neurol.* 19:1-6.